

CLINICAL, HISTOLOGIC, AND HISTOMORPHOMETRIC EVALUATION OF MINERALIZED SOLVENT-DEHYDRATED BONE ALLOGRAFT (PUROS) IN HUMAN MAXILLARY SINUS GRAFTS

Sammy S. Noubissi, DDS
 Jaime L. Lozada, DDS
 Philip J. Boyne, DMD
 Michael D. Rohrer, DDS, MS
 Donald Clem, DDS, MS
 Jay S. Kim, PhD
 Hari Prasad, MDT

KEY WORDS

Bone graft
Autograft
Allograft
Xenograft
Sinus augmentation
Mineralized bone allograft

Sammy S. Noubissi, DDS, is a former graduate student in the Graduate Program in Implant Dentistry, Loma Linda University, Loma Linda, Calif, and is in private practice in Chevy Chase, Md. Address correspondence to Dr Noubissi at 4701 Willard Avenue, Suite 106, Chevy Chase, MD 20815 (e-mail: sammyynoubissi@comcast.net).

Jaime L. Lozada, DDS, is professor and director in the Graduate Program in Implant Dentistry, Loma Linda University, Loma Linda, Calif.

Philip J. Boyne, DMD, is in the Department of Oral Surgery, Division of Plastic Surgery, Loma Linda University, Loma Linda, Calif.

Michael D. Rohrer, DDS, MS, is professor and director and Hari Prasad, MDT, is a senior research scientist at the Hard Tissue Research Laboratory, University of Minnesota School of Dentistry, Minneapolis, Minn.

Donald Clem, DDS, MS, is in private practice in periodontics in Fullerton, Calif.

Jay S. Kim, PhD, is a biostatistician in the Dental Education Services, Loma Linda University, Loma Linda, Calif.

Demineralized freeze-dried bone allografts (DFDBA) have been successfully used alone or in composite grafts for many decades. Little research has been done on the effect of retaining the mineral content of bone allografts. This study histologically and histomorphometrically evaluated a new mineralized bone allograft material placed in human atrophic maxillary sinuses. Seven partially edentulous patients requiring sinus grafts before implant placement were selected for this study. Their age range was 56 to 81 years (mean 67.7 years). Test grafts consisted of a mineralized solvent-dehydrated cancellous bone allograft, and control grafts were a composite of DFDBA and deproteinized bovine bone xenograft (1:1). Bilateral cases (n = 3) received both test and control grafts on opposite sides, and unilateral cases received either a test (n = 3) or control (n = 1) graft only. At 10 months, core biopsies were taken from each graft site, and dental implants were placed into the augmented bone. All bone grafts resulted in new bone formation and all implants osseointegrated. Test grafts resorbed and were replaced by newly formed bone significantly faster and in greater quantities than were control grafts. No complications with grafts or implants were noted. Both test and control grafts achieved excellent results. The faster bone formation observed with the test graft may be due, in part, to its smaller particle size compared with the bovine portion of the control graft. Test grafts were either replaced by new bone or displayed new bone-to-particle surface contact in higher percentages than did control grafts. No differences in osseointegration or graft stability were noted 2 years after the study.

INTRODUCTION

Jaw atrophy resulting from tooth loss, periodontal disease, use of a removable prosthesis, or pneumatization of the sinus can reduce or eliminate the residual maxillary ridge and significantly compromise a person's ability to function.¹⁻⁴ Although prosthetic rehabilitation alone can sometimes help improve function, facial support, lip competence, and facial esthetics,⁵ the development of sufficient bone volume for implant placement⁶ can often be addressed only by reconstructing the hard tissue anatomy through bone grafting. Autogenous bone meets all necessary physicochemical and biological requirements of a graft and can synthesize new bone at the implantation site (osteogenesis), form new bone by recruiting host mesenchymal stem cells that differentiate into osteoblasts (osteoiduction), and serve as a scaffold for new bone ingrowth and vascularization from the surrounding tissues (osteoconduction).^{7,8} Inherent limitations in the use of autogenous bone grafts include the dimensions, quality, and quantity of obtainable bone⁹; increased operating time and cost for graft harvesting; and donor-site morbidity.¹⁰

Allogenic (human) and xenogenic (animal, eg, bovine) bone grafts are the most common alternatives to autogenous bone, but both harbor slight risk of adverse immunologic reactions and infection,⁸ and neither heal as predictably as fresh, autogenous bone.¹¹⁻¹⁴ Demineralized freeze-dried bone allografts (DFDBA) have been clinically used for over 40 years. The process of demineralization exposes the bone morphogenetic protein (BMP) present

in the tissue, which has the capacity to induce a phenotypic change of host pluripotential cells into osteoblasts and cause an orderly sequence of endochondral osteogenesis throughout the implanted area.^{12,15,16} However, several variables can negatively affect the osteoinductive capacity of the BMP, including donor age¹⁷ and factors in tissue processing (eg, retrieval time and temperature,¹⁸ sterilization method¹⁹). Consequently, clinical results with DFDBA have been mixed. The influence of mineralization (calcium) on the clinical performance of allogenic bone grafts still remains unclear.^{13,15,20}

More recently, deproteinized mineralized bovine bone xenografts have been used for grafting. To prevent antigenicity, the bone tissue is chemically treated to remove its organic components (calcium-deficient carbonate apatite).²¹ When processed under low heat (300°C), the exact trabecular architecture, porosity, and apatite crystalline content of the natural bone are maintained,^{8,21} but the mineral particles are doubled in size.²² Although this material appears to lack osteoinductive properties,^{21,23,24} it still undergoes physiologic remodeling and becomes incorporated into bone over time.^{21,23} Mixed clinical results with this bovine bone product have prompted some clinicians to recommend its use only as a composite graft with autogenous or allogenic bone when augmenting the alveolar ridge.²¹

This article reports on the results of a prospective clinical study that analyzed the quantity and quality of new bone formed in the maxillary sinuses of human subjects grafted with a new mineralized solvent-dehydrated cancellous bone allograft compared with a composite graft of DFDBA

and deproteinized mineralized bovine bone.

MATERIALS AND METHODS

This prospective study was conducted according to the research standards for human subjects established by the Graduate Program in Implant Dentistry and Institutional Review Board (IRB) of Loma Linda University, Loma Linda, Calif (IRB approval 51122).

Patients

Study candidates were consecutive patients from the Graduate Program in Implant Dentistry at Loma Linda University School of Dentistry who presented with less than 5 mm of residual bone inferior to the maxillary sinus floor unilaterally or bilaterally and who met the study's selection criteria (Table 1). A comprehensive diagnostic workup was performed to thoroughly evaluate each candidate. This included a review of the patient's medical and dental histories, complete oral and radiographic evaluations, and fabrication of mounted study casts. A surgical template to guide placement of the implants relative to the planned restoration was created from a prosthetic wax-up. The treatment plan, study requirements, and alternative options were reviewed, and each patient signed an informed consent form before admission into the study. Presurgical intraoral photographs (Fujichrome Sensica 100 ASA color film) were taken of the maxillary and mandibular ridges and dentition, and pre- and postoperative instructions were provided orally and in writing to each patient.

Medication regimen

Before surgery, each patient was prescribed 2 g of amoxicillin (or

erythromycin if sensitive to penicillin derivatives) (Novopharm, Toronto, Canada) 1 tablet 4 times daily beginning the day before surgery for a total of 10 days. On the day of surgery, each patient also received 800 mg of ibuprofen. Postoperative instructions included rinsing 3 times daily for 2 weeks with 0.12% chlorhexidine gluconate (Peridex, Procter and Gamble, Cincinnati, Ohio). Patients were instructed to try not to blow their noses for at least 3 days after surgery and to cough or sneeze with an open mouth to prevent dislodging the graft. In addition, the application of pressure and ice at the surgical site, elevation of the head, and rest were recommended. Analgesics were prescribed to control pain and discomfort.

Graft materials

Test grafts consisted of a 100% large particle mineralized cancellous allograft (Puros Cancellous Particulate, Zimmer Dental Inc, Carlsbad, Calif), which was prepared from cancellous donor bone treated for biological safety through a 5-step proprietary process (Tutoplast Process, Tutogen Medical GmbH, Neunkirchen am Brand, Germany): (1) delipidization, (2) osmotic contrast treatment, (3) oxidation treatment with hydrogen peroxide, (4) solvent dehydration, and (5) limited-dose gamma irradiation (17.8 Gy).^{8,25} Control grafts consisted of a 1:1 combination of DFDBA (Musculoskeletal Transplant Foundation, Holmdel, NJ; particle size 750–1000 μm) and deproteinized mineralized bovine bone (Bio-Oss, Geistlich AG, Wolhusen, Switzerland) (Table 2). In cases requiring bilateral sinus grafts ($n = 3$), test and control grafts were placed on opposite sides in the same pa-

Inclusion Criteria	Exclusion Criteria
1. Ability to read, comprehend, and sign written informed consent	1. History of bruxism
2. Age range 40 to 80 years	2. Previously grafted sinuses needing regrafting
3. Medical history that will fall within ASA* II or I classification	3. Acute or chronic sinusitis
4. Have a complete or partially edentulous posterior maxilla with <5 mm of residual bone (SA-4) bilaterally or unilaterally, as measured through tomographic and panoramic radiographs	4. Inability for the patient to perform proper or acceptable oral hygiene
5. Availability for monitoring during the entire course of the study	5. Sinus membrane perforation involving more than half the surgically exposed membrane
6. Any active periodontal disease must be treated before surgical intervention	6. Current steroid therapy in excess of 5 mg prednisone per day
	7. Pulmonary disease
	8. Pregnancy or planned pregnancy or nursing during the course of the study
	9. Mental or psychiatric disorders that will impair understanding and compliance with necessary procedures
	10. Patients unwilling to follow a smoking-cessation protocol as defined by the standards of the Loma Linda University graduate program in implant dentistry

*ASA = American Association of Anesthesiologists.

tient. In cases requiring unilateral sinus grafts, patients received either a test ($n = 3$) or control ($n = 1$) graft only.

Dental implants

Multithreaded tapered screw-type implants with microtextured surfaces (Tapered Screw-Vent MTX, Zimmer Dental Inc) were placed. Implant lengths and diameters were determined according to the needs of each patient.

Surgical procedures

Graft Placement

Immediately before surgery, patients were asked to rinse with 0.12% chlorhexidine for 2 minutes. Anesthesia was administered by local infiltration with

mepivacaine hydrochloride 2% (Polocaine, AstraZenica Pharmaceuticals LP, Wilmington, Del) with 1:20 000 epinephrine (Astra USA Inc, Westborough, Mass). An open-sinus grafting procedure with a hinged-window osteotomy technique as described by Tatum²⁶ and Smiler et al²⁷ was used. In the event that a tear in the Schneiderian membrane occurred during surgery, a bioabsorbable collagen membrane (BioMend, Zimmer Dental Inc) was placed over the perforation with a 2- to 3-mm overlap beyond the tear before graft placement. After grafting, the soft tissues were approximated and sutured (3-0, Vicryl, Ethicon, Somerville, NJ). The sutures were removed 2 weeks later after soft tissue healing, and the graft was allowed to heal for 10 months with monthly patient recall during that time.

TABLE 2
Patient demographics

No.	Patient		Type of Sinus Graft	
	Gender	Edentulism	Unilateral	Contralateral
1	Female	Partial	Test sample*	Control sample†
2	Male	Partial	Test sample	Control sample
3	Male	Complete	Test sample	Control sample
4	Female	Partial	Control sample	—
5	Female	Partial	Test sample	—
6	Female	Partial	Test sample	—
7	Female	Partial	Test sample	—

*Test sample = 100% Puros.

†Control sample = 50% Bio-Oss + 50% demineralized freeze-dried bone allografts.

Biopsy and Implantation Procedures

Before the biopsy, the bone height between the residual crestal ridge and the newly created sinus floor, the buccopalatal direction of the osteotomy, and the radiographic appearance of the grafted sinuses were radiographically assessed with panoramic and tomographic X rays. Biopsies were collected at the projected implantation site and, where applicable, with the residual ridge bone. Attempts were made to obtain the biopsy core from the center of the graft buccopalatally and mesiodistally. The 2-mm diameter biopsy was harvested with a standardized trephine drill from the alveolar crest and ended at the predetermined depth of implant placement. The collected core was kept in the trephine drill and sent to the laboratory for processing. Immediately after the biopsy, the site was obliterated through surgical placement of a root form dental implant according to the implant manufacturer's protocol.

Histologic evaluation

Histologic Processing

The specimens were placed in 10% neutral buffered formalin and transported to the Hard

Tissue Research Laboratory at the University of Minnesota School of Dentistry. Immediately after the specimens were received, the bone cores were dehydrated with a graded series of alcohols for 9 days. After dehydration, the specimens were infiltrated for 20 days with a light-curing embedding resin (Technovit 7200 VLC, Kulzer, Wehrheim, Germany) and constant shaking at normal atmospheric pressure. The specimens were then embedded and polymerized by 450 nm light at a specimen temperature that never exceeded 40°C. By using a cutting and grinding method described by Donath and Breuner²⁸ and Rohrer and Schubert,²⁹ the specimens were cut to a thickness of 150 μ m (Exakt cutting/grinding system, Exakt Technologies, Oklahoma City, Okla) and then polished to a thickness of 45 μ m with a series of polishing sandpaper discs from 800 to 2400 grit (Exakt microgrinding system) followed by a final polish with 0.3- μ m alumina polishing paste. The slides were stained with Stevenel's blue and Van Gieson's picro fuchsin.

Histomorphometric Analysis

Photomicrographs were obtained with a Zeiss Axiolab photomicro-

scope (Carl Zeiss, Jena, Germany) and a Nikon Coolpix 4500 digital camera (Nikon Corp, Japan). All core specimens were photographed at a fixed focal point and $\times 25$ magnification for histomorphometric evaluation. Histomorphometric measurements were completed with a Macintosh G4 computer (Apple, Cupertino, Calif) and a public-domain image program (NIH Image, US National Institutes of Health, and available on the Internet at <http://rsb.info.nih.gov/nih-image/>) in combination with Adobe Photoshop (Adobe, San Jose, Calif). Identifying the new bone formation and differentiation from the residual graft particles was accomplished by evaluating the different maturity levels between newly formed bone and graft particles by using differential staining qualities, evaluating the different polarization patterns, as well as evaluating the presence or absence of osteocytes in lacunae. The following parameters were measured: (1) percentage of newly formed bone, (2) percentage of residual graft material, (3) percentage of residual graft material directly in contact with bone, and (4) percentage of fibrous tissue. These parameters were evaluated in both control and experimental sites.

Statistical Analyses

If the response variables were to be normally distributed, a paired *t* test at significant level $\alpha = 5\%$ was performed. If the response variables were not to be normally distributed, a Wilcoxon Mann-Whitney rank test was performed at significant level $\alpha = 5\%$. A paired *t* test was used to compare bone density in the experimental and control sites from

TABLE 3
Summary of histomorphometric findings (%)*

Graft	Newly Formed Bone	Residual Graft Material	Residual Graft in Contact With Bone
Test	40.33	4.67	54.33
Control	38.75	15.00	34.75

*Statistical significance of clinical differences could not be determined because of small sample size.

data obtained by computerized tomography.

RESULTS

No clinical complications were noted at any time during this study. All dental implants osseointegrated and were successfully restored. Histomorphometric results of this analysis are summarized in Table 3, and histologic results are presented as follows:

Patient 1

Test Sample

Low-power photomicrographs showed a core composed of very thick, dense trabeculae. Cancellous bone was not uniformly

distributed throughout the core, but most of the bone was quite mature. High-power photomicrographs showed new bone had formed and was in intimate contact with the surface of the residual Puros particles (Figure 1A).

Control Sample

Low-power photomicrographs showed a core with fairly thick trabeculae in which numerous Bio-Oss particles were observed, which were concentrated in several areas rather than uniformly distributed throughout the core. The core itself appeared solid with good integrity. High-power photomicrographs showed the formation of new trabeculae

around and bridging large Bio-Oss particles to form a cancellous network, whereas DFDBA particles were incorporated and resorbing in newly forming bone (Figure 1B).

Patient 2

Test Sample

Low-power photomicrographs showed that the trabeculae were not well connected and that the core did not have much integrity. High-power photomicrographs showed new bone had formed of the surfaces of the residual Puros particles (Figure 2A).

Control Sample

Low-power photomicrographs showed that the residual Bio-Oss was present as 1 large piece. Many very small control-graft particles were present and not incorporated into new bone formation (Figure 2B). High-power photomicrographs showed that bone had grown in contact with the large Bio-Oss particle and that

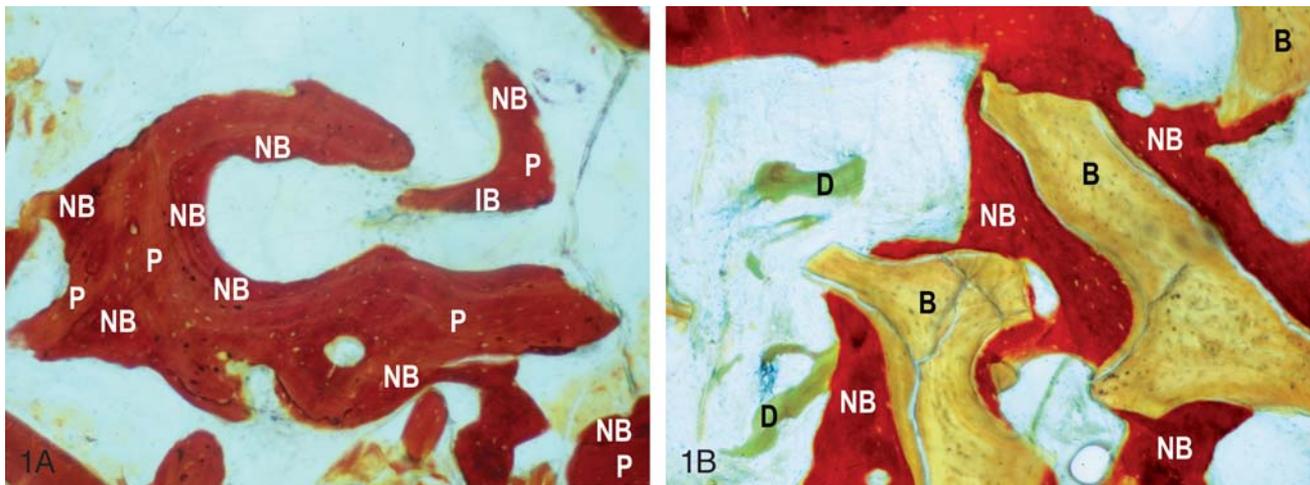

FIGURE 1. (A) Patient 1, test graft: Puros (P) particles undergoing resorption exhibited intimate surface contact with new bone (NB) (original magnification $\times 10$). (B) Patient 1, control graft: New bone connected large, intact Bio-Oss (B) particles, and demineralized freeze-dried bone allografts (D) particles underwent resorption (original magnification $\times 10$).



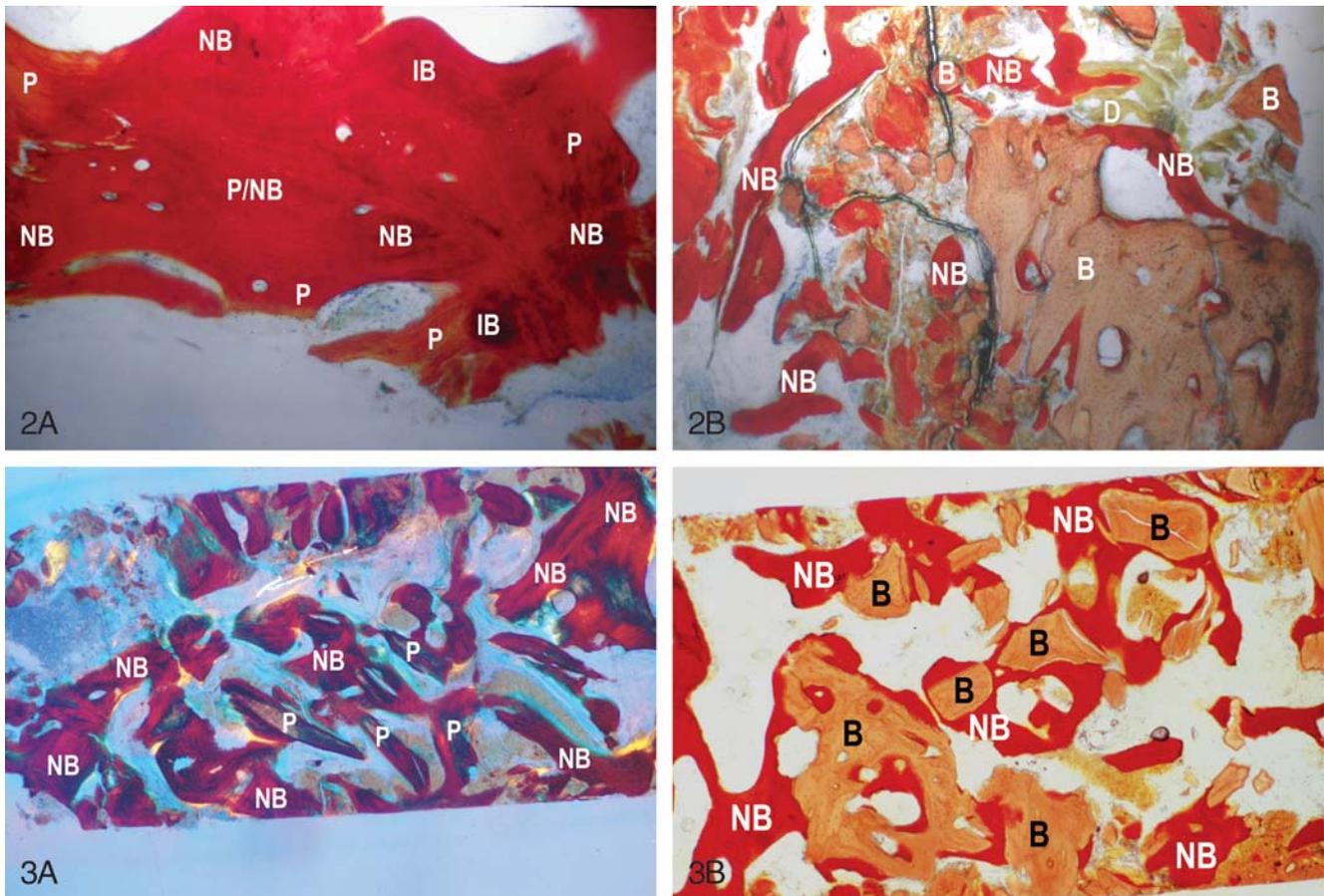

FIGURES 2 and 3. FIGURE 2. (A) Patient 2, test graft: Puros (P) particles underwent resorption. Puros particles were so well incorporated in new bone (NB and P/NB) and immature bone (IB) (in dark red) that their delineation was barely perceptible (original magnification $\times 4$). (B) Patient 2, control graft: New bone (NB) grew on the outer edges and inside a former Haversian canal of a large Bio-Oss (B) particle. Numerous smaller pieces of Bio-Oss were not incorporated in new bone in contrast to incorporated demineralized freeze-dried bone allografts (D) particles (original magnification $\times 4$). FIGURE 3. (A) Patient 3, test graft: Puros (P) particles were well incorporated and often difficult to differentiate from new bone (NB). The entire bone core demonstrated excellent integrity with dense, thick trabeculae (original magnification $\times 4$). (B) Patient 3, control graft: Bio-Oss (B) particles made up a substantial portion of the cancellous bone pattern and were surrounded by new bone (NB) (original magnification $\times 4$).

new bone formation was present in the former Haversian canal of the particle.

Patient 3

Test Sample

Low-power photomicrographs showed a core with good integrity and dense, thick trabeculae. Graft particles were so well integrated that it was nearly impossible to differentiate them from the new bone (Figure 3A). High-power photomicrographs showed new bone formation surrounding some Puros particles.

Control Sample

Low-power photomicrographs showed a core with very good integrity and a good cancellous pattern. Bio-Oss particles made up a substantial portion of the cancellous bone pattern (Figure 3B). High-power photomicrographs showed various areas of bone surrounding Bio-Oss particles.

Patient 4

Control Sample Only

Low-power photomicrographs showed a fairly solid core with

good bone formation around Bio-Oss particles. The cancellous network was well formed with good, thick trabeculae bridging among the Bio-Oss particles (Figure 4). High-power photomicrographs showed new bone formation around Bio-Oss particles.

Patient 5

Test Sample Only

Low-power photomicrographs showed a short core with fairly thick, connected trabeculae. Puros particles were very well



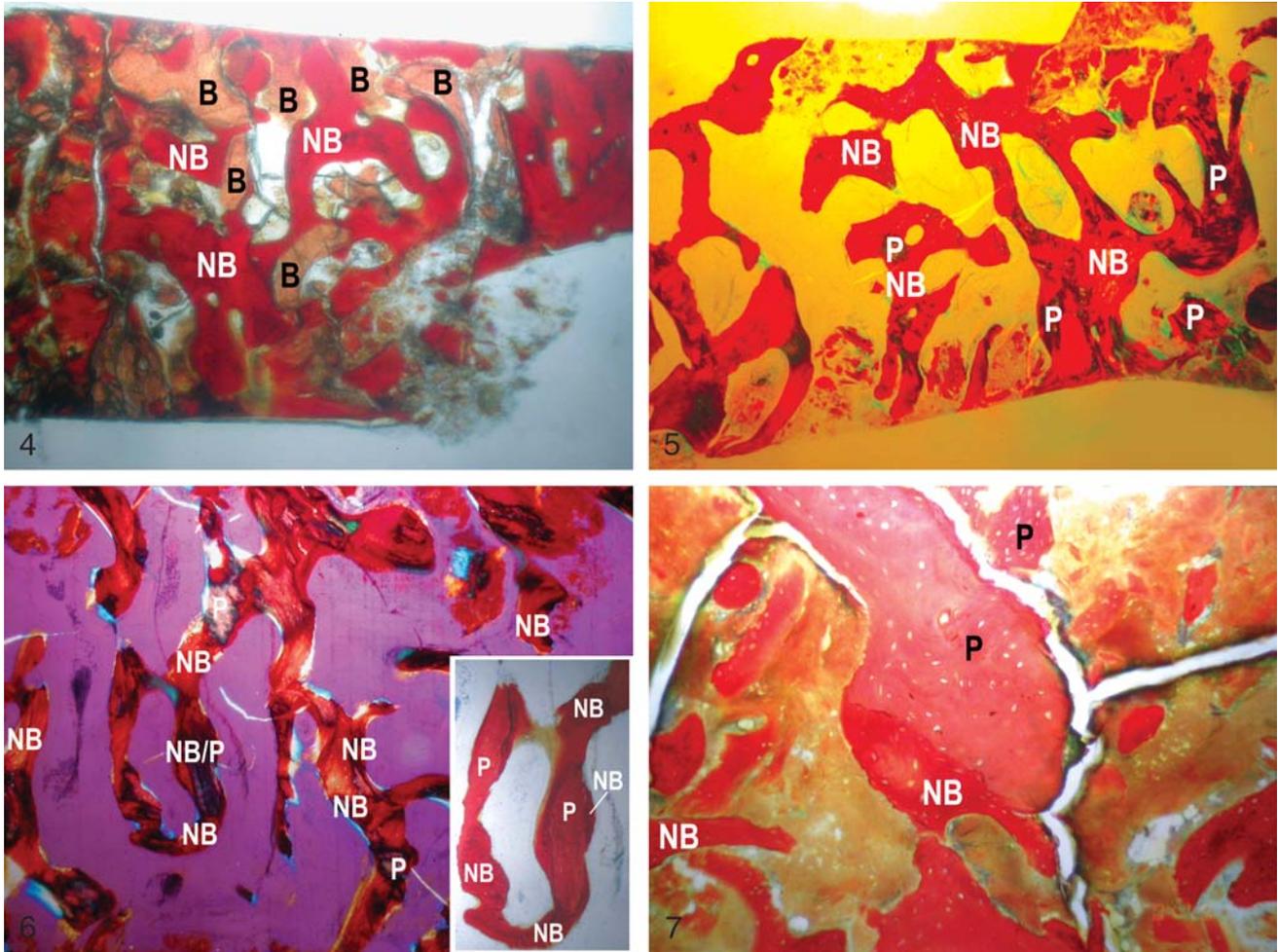

FIGURES 4–7. FIGURE 4. Patient 4, control graft: Large Bio-Oss (B) particles were bridged by new bone (NB) formation on their surfaces (original magnification $\times 4$). FIGURE 5. Patient 5, test graft: Resorbing Puros (P) particles are visible as dark areas within significant new bone (NB) formation (red areas). Puros leaves new bone behind as it resorbs (original magnification $\times 4$). FIGURE 6. Patient 6, test graft: Puros (P) graft particles were incorporated in new bone (NB) and underwent resorption as the new bone formed (original magnification $\times 4$, polarized). Enlargement (insert) shows the pattern of allograft incorporation more clearly (original magnification $\times 10$). FIGURE 7. Patient 7, test graft: Puros (P) particles are difficult to distinguish from new bone (NB) (original magnification $\times 10$).

integrated into newly formed bone and were very hard to detect even in high-power photomicrographs (Figure 5).

Patient 6

Test Sample Only

Low-power photomicrographs showed a small bone core of cancellous bone with connected trabeculae. Differentiation could be noted between new bone formation and small, incorporated graft particles (Figure 6a). High-power photomicrographs showed

the Puros particles more clearly (Figure 6b).

Patient 7

Test Sample Only

Low-power photomicrographs showed a fairly long bone core with good integrity consisting of thin, interconnected trabeculae. Puros particles were difficult to distinguish in newly formed bone. In high-power photomicrographs, a lamellar pattern of mature bone could be seen around the Puros particles (Figure 7).

DISCUSSION

Histologic examination revealed that graft turnover (resorption and replacement by new bone) occurred more rapidly with the test grafts compared with the composite control grafts. This may be attributable, in part, to structural changes that occur in the mineral phase of deproteinized bovine bone xenograft during heat processing at 300°C , which enlarges the xenograft mineral particles to approximately twice the size of mineralized bone allograft particles.²² In

comparison, processing does not change the mineral particle size of mineralized bone allograft, which retains a bonelike structure with interconnecting porosity.²²

The fear of bovine spongiform encephalopathy (BSE) ("mad cow disease") transferring to humans (although no report has been made in the literature)^{30,31} and the discovery of human immunodeficiency viruses surviving in allogenic bone after tissue processing³² have underscored concerns about disease transmission from xenografts and allografts. The internationally accepted definition of sterility is the absence of any viable pathogen (eg, bacteria, viruses, fungi, protozoa).³³ Energy (eg, ultraviolet light, heat, irradiation) or chemicals (eg, formalin, betapropiolactone, alcohols) commonly applied during tissue processing are effective in killing most pathogens or rendering them incapable of infection or replication by changing their protein structure or deoxyribonucleic acid or ribonucleic acid sequences.³⁴

Of greater concern are infectious protein particles, called prions, which lack the nucleic acids common to viruses, bacteria, fungi, and parasites. Consequently, prions are extremely resistant to conventional inactivation procedures.^{30,35-46} Prion-related diseases are a group of fatal neurodegenerative disorders that cause a spongiform change in the gray matter of the brain and the accumulation of prion proteins within the central nervous systems of both humans (eg, Creutzfeldt Jacob disease) and animals (eg, BSE, scrapie).⁴⁷ Several substances have been reported to effectively inactivate prions, including solvent-dehydration used in the processing of the mineralized bone allograft used in this study.⁴⁸⁻⁵²

It is important to note that modern tissue-processing techniques, adherence to good manufacturing practices, rigid screening of potential tissue donors, and sterility-validation studies minimize the risk of disease transmission from banked tissues.^{31,53,54} All the heterogeneous tissues used in the present study thus offered a safe and effective alternative to autogenous bone for augmenting the maxillary sinus.

CONCLUSIONS

Test and control grafts both resulted in successful new bone formation. Test-graft particles resorbed and were replaced by new bone significantly faster than were control-graft particles. These 2 findings confirm a more rapid resorption and replacement by new bone with Puros. Two years after the completion of the study, no differences in osseointegration or stability were noted among implants placed in test and control sites.

ACKNOWLEDGMENTS

The authors thank Christoph Schöpf, MS, and Michael M. Warner, MA, for assistance.

REFERENCES

1. Golds L. The prosthetic treatment in the presence of gross resorption of the mandibular alveolar ridge. *J Dent*. 1985;13:91-101.
2. Burchardt H. Biology of bone transplantation. *Orthop Clin North Am*. 1987;18:187-195.
3. Horowitz RA. The use of osteotomes for sinus augmentation at the time of implant placement. *Compend Contin Educ Dent*. 1997;18:441-452.
4. Summers RB. Sinus floor elevation with osteotomes. *J Esthet Dent*. 1998;10:164-171.
5. Schultz-Mosgau S, Schliephake H, Schultze-Mosgau S, Neukam FW. Soft tissue profile changes after autogenous iliac crest onlay grafting for the extremely atrophic maxilla. *J Oral Maxillofac Surg*. 2000;58:971-975.
6. Misch CM, Misch CE, Resnik RR, Ismail YH. Reconstruction of maxillary alveolar defects with mandibular symphysis grafts for dental implants: a preliminary report. *Int J Oral Maxillofac Implants*. 1992;7:360-366.
7. Albee FH. Fundamentals in bone transplantation. Experiences in three thousand bone graft operations. *JAMA*. 1923;81:1429-1432.
8. Tadic D, Epple M. A thorough physicochemical characterisation of 14 calcium phosphate-based bone substitution materials in comparison to natural bone. *Biomaterials*. 2004;25:987-994.
9. Moriarty JD, Godat MS, Cooper LF. Dental implant placement and restoration in a mandibular ridge previously restored with hydroxylapatite augmentation and a dermal graft: a clinical report. *J Prosthet Dent*. 1999;82:379-383.
10. Reddi AH, Weintraub S, Muthukumar N. Biological principles of bone induction. *Orthop Clin North Am*. 1987;18:207-212.
11. Matsumoto MA, Filho HN, Francischone CE, Consolaro A. Microscopic analysis of reconstructed maxillary alveolar ridges using autogenous bone grafts from the chin and iliac crest. *Int J Oral Maxillofac Implants*. 2002;17:507-516.
12. Urist MR, Strates BS. Bone morphogenetic protein. *J Dent Res*. 1971;50:1392-1406.
13. Glowacki J, Altobelli D, Mulliken JB. The fate of mineralized and demineralized osseous implants in cranial defects. *Calcif Tissue Int*. 1981;33:71-76.
14. Alonso N, Almeida OM, Jorgetti V, Amarante MTJ. Cranial versus iliac onlay bone grafts in the facial skeleton: a macroscopic and histomorphometric study. *J Craniofac Surg*. 1995;6:113-118.
15. Mulliken JB, Glowacki J, Kaban LB, Folkman J, Murray JE. Use of demineralized allogeneic bone implants for the correction of maxillocraniofacial deformities. *Am Surg*. 1981;194:366-372.
16. Urist MR. Surface-decalcified allogeneic bone (SDAB) implants. A preliminary report of 10 cases and 25 comparable operations with undecalcified lyophilized bone implants. *Clin Orthop Relat Res*. 1968;56:37-50.
17. Schwartz Z, Sompers A, Mellonig JT, et al. Ability of commercial demineralized freeze-dried bone allograft to in-

duce new bone formation is dependent on donor age but not gender. *J Periodontol.* 1998;69:470-478.

18. Moore TM, Artal R, Arenas M, Gendler E. Influence of postmortem time and temperature on osteoinductive activity of demineralized microperforated ethylene oxide-sterilized syndeneic bone implant in the rat. *Clin Orthop Relat Res.* 1990;259:239-244.

19. Urist MR, Mikulski A, Boyd SD. A chemosterilized antigen-extracted autodigested alloimplant for bone banks. *Arch Surg.* 1975;110:416-428.

20. Rummelhart JM, Mellonig JT, Gray JL, Towle HJ. A comparison of freeze-dried bone allograft and demineralized freeze-dried bone allograft in human periodontal osseous defects. *J Periodontol.* 1989;60:655-663.

21. Gross JS. Bone grafting materials for dental applications: a practical guide. *Compend Contin Educ Dent.* 1997;18:1013-1036.

22. Rogers KD, Daniels P. An x-ray diffraction study of the effects of heat treatment on bone mineral microstructure. *Biomaterials.* 2002;23:2577-2585.

23. Hislop WS, Finlay PM, Moos KF. A preliminary study into the uses of anorganic bone in oral and maxillofacial surgery. *Br J Oral Maxillofac Surg.* 1993;31:149-153.

24. Pinholt EM, Bang G, Haanaes HR. Alveolar ridge augmentation in rats by Bio-Oss. *Scand J Dent Res.* 1991;99:154-161.

25. Günther KP, Scharf H-P, Pesch H-J, Puhl W. Osteointegration lösungsmittel-konservierter Knoche-transplantate im Tiermodell. *Osteologie.* 1995;5:4-12.

26. Tatum OH Jr. Maxillary and sinus implant reconstructions. *Dent Clin North Am.* 1986;30:207-229.

27. Smiler DG, Johnson PW, Lozada JL, et al. Sinus lift and endosseous implants: treatment of the atrophic posterior maxilla. *Dent Clin North Am.* 1992;36:151-186.

28. Donath K, Breuner G. A method for the study of undercalcified bones and teeth with attached soft tissues. The Sage-Schiff (sawing-grinding) technique. *J Oral Pathol.* 1982;11:318-326.

29. Rohrer MD, Schubert CC. The Cutting-grinding technique for histological preparation of undecalcified bone and bone-anchored implants: improvement in instrumentation and procedures. *Oral Surg Oral Med Oral Pathol Oral Radiol Endod.* 1992;74:73-78.

30. Sogal A, Tofe AJ. Risk assessment of bovine spongiform encephalopathy transmission through bone graft material derived from bovine bone used for dental applications. *J Periodontol.* 1999;70:1053-1063.

31. Simonds RJ, Holmberg SD, Hurwitz RL, et al. Transmission of human immunodeficiency virus type 1 from a seronegative organ and tissue donor. *N Engl J Med.* 1992;326:726-732.

32. Marthy S, Richter M. Human immunodeficiency virus activity in rib allografts. *J Oral Maxillofac Surg.* 1998;56:474-476.

33. American National Standard. *Sterilization of Health Care Products—Requirements for Validation and Routine Control—Radiation Sterilization.* ANIS/AAMI/ISO 11137-1994. Arlington, Va: Association for the Advancement of Medical Instrumentation; 1995.

34. Lwoff A, Anderson TF, Jacob F. Remarques sur les caractéristiques de la particule virale infectieuse. *Ann Inst Pasteur (Paris).* 1959;97:281-289.

35. Brown P, Liberski PP, Wolff A, Gajdusek DC. Resistance of scrapie infectivity to steam autoclaving after formaldehyde fixation and limited survival after ashing at 360 degrees C: practical and theoretical implications. *J Infect Dis.* 1990;161:467-472.

36. Taylor DM, McConnell I, Fernie K. The effect of dry heat on the ME7 strain of mouse-passage scrapie agent. *J Gen Virol.* 1996;77:3161-3164.

37. Bolton DC, McKinley PM, Prusiner SB. Identification of a protein that purifies with the scrapie prion. *Science.* 1982;218:1309-1311.

38. Bolton DC, McKinley MP, Prusiner SB. Molecular characteristics of the major scrapie prion protein. *Biochemistry.* 1984;23:5898-5906.

39. Gabizon R, Prusiner SB. Prion liposomes. *Biochem J.* 1990;266:1-14.

40. Safar J, Ceroni M, Piccardo P, et al. Subcellular distribution and physicochemical properties of scrapie associated precursor protein and relationship with scrapie agent. *Neurology.* 1990;40:503-508.

41. Bellinger-Kawahara C, Diener TO, McKinley MP, Groth DF, Smith DR, Prusiner SB. Purified scrapie prions resist inactivation by procedures that hydrolyze, modify, or shear nucleic acids. *Virology.* 1987;160:271-274.

42. Alper T, Cramp WA, Haig DA, Clarke MC. Does the agent of scrapie

replicate without nucleic acid? *Nature.* 1967;214:764-766.

43. Bellinger-Kawahara C, Cleaver JE, Diener TO, Prusiner SB. Purified scrapie prions resist inactivation by UV irradiation. *J Virol.* 1987;61:159-166.

44. McKinley MP, Masiarz FR, Isaacs ST, Hearst JE, Prusiner SB. Resistance of the scrapie agent to inactivation by psoralens. *Photochem Photobiol.* 1983;37:539-545.

45. Prusiner SB. Novel proteinaceous infectious particles cause scrapie. *Science.* 1982;216:136-144.

46. Brown P, Wolff A, Gajdusek DC. A simple and effective method for inactivating virus infectivity in formalin-fixed samples from patients with Creutzfeldt-Jakob disease. *Neurology.* 1990;40:887-890.

47. Porter SR. Prion disease. Possible implications for oral health. *J Am Dent Assoc.* 2003;134:1486-1491.

48. Prusiner SB, Groth DF, McKinley MP, Cochran SP, Bowman KA, Kasper KC. Thiocyanate and hydroxyl ions inactivate the scrapie agent. *Proc Natl Acad Sci U S A.* 1981;78:4606-4610.

49. Prusiner SB, McKinley MP, Bolton DC, et al. Prions: methods for assay, purification and characterization. In: Maramorosch K, Koprowski H, eds. *Methods in Virology.* New York, NY: Academic Press; 1984:293-345.

50. Prusiner SB, Groth D, Serban A, Stahl N, Gabizon R. Attempts to restore scrapie prion infectivity after exposure to protein denaturants. *Proc Natl Acad Sci U S A.* 1993;90:2793-2797.

51. Taylor DM, Woodgate SL, Atkinson MJ. Inactivation of the bovine spongiform encephalopathy agent by rendering procedures. *Vet Rec.* 1995;137:605-610.

52. Taylor DM, Woodgate SL, Fleetwood AJ, Cawthorne RJG. Effect of rendering procedures on the scrapie agent. *Vet Rec.* 1997;141:643-649.

53. Marthy S, Richter M. Human immunodeficiency virus activity in rib allografts. *J Oral Maxillofac Surg.* 1998;56:474-476.

54. Buck BE, Resnick L, Shah SM, Malinin TI. Human immunodeficiency virus cultured from bone. Implications for transplantation. *Clin Orthop Relat Res.* 1990;251:249-253.